

# The use of soft tissue laser in everyday modern dental practise.

## DIGITAL VS ANALOGICAL

**Author: Stefan Ilievski**  
**Co-author: Spase Sulev**

**Mentor: Prof. D-r Kiro Papakoca**  
**Co-mentor: D-r Sonja Rogoleva**

**INTRODUCTION**

**CASE 2:  
DENTAL  
CROWN  
ELEVATION**

**CONCLUSION**

**CASE 1:  
GINGIVAL  
HIPERPLASIO  
N**

**CASE 3:  
GENERALIZED  
CHRONIC  
GINGIVITIS**

# Introduction

Introduction: Modern technology advances presented through high-tech appliances such as the laser, allows us to ideally perform a number of procedures, simply, quickly and with great success in the treatment itself. Dental diode soft tissue lasers allow classical surgery to be replaced by a more up-to-date solution.



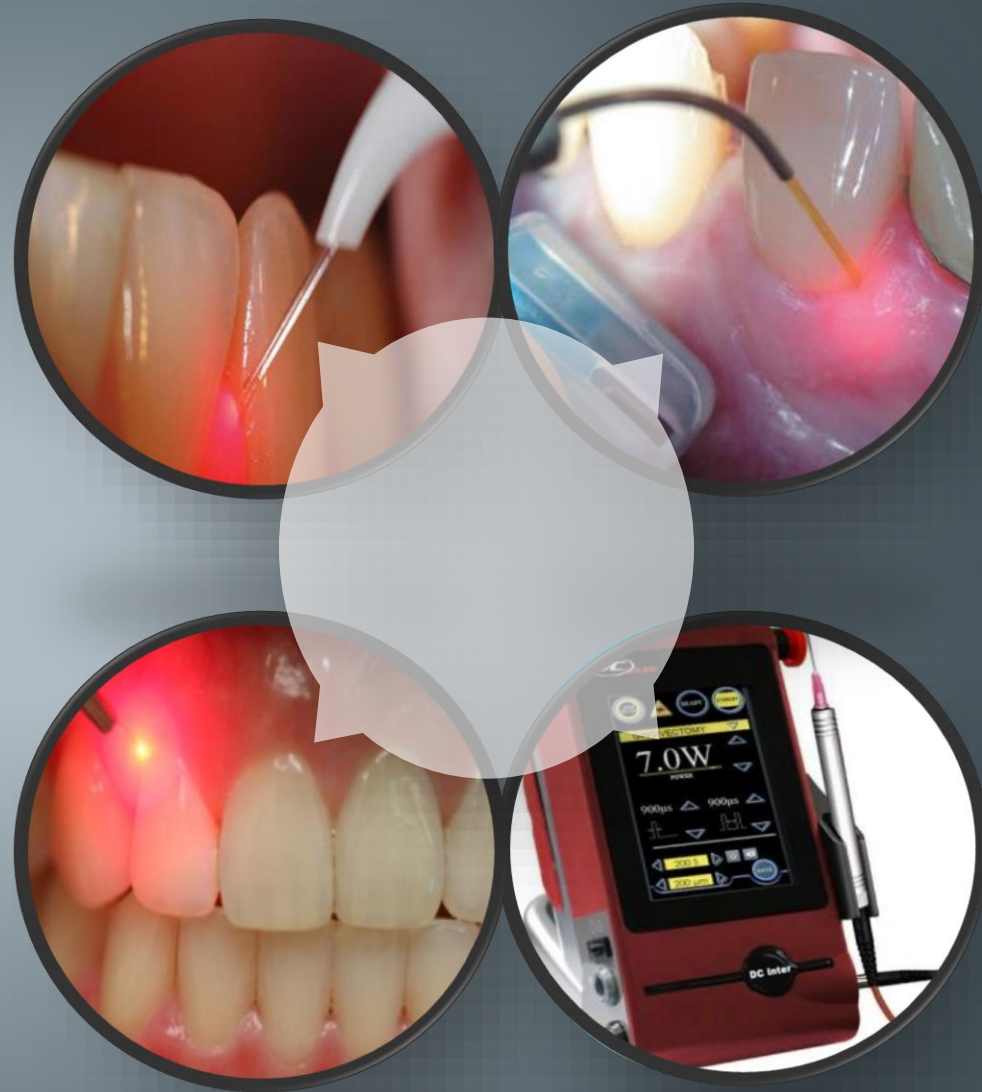

# Soft tissue applications

```
graph TD; A[Soft tissue applications] --- B[Laser-assisted soft tissue curettage and peri-apical surgery]; A --- C[Bacterial decontamination]; A --- D[Gingivoectomy and gingivoplasty]; A --- E[Gingival retraction for impressions]; A --- F[Implant exposure];
```

Laser-assisted  
soft tissue  
curettage and  
peri-apical  
surgery

Bacterial  
decontamination

Gingivoectomy  
and  
gingivoplasty

Gingival  
retraction for  
impressions

Implant  
exposure

# DIGItal vs analogical

<b>Subject</b>	<b>Laser Surgery</b>	<b>Traditional Surgery</b>
<i>Anesthesia</i>	<i>No or mild</i>	<i>Yes</i>
<i>Bleeding</i>	<i>No or minimal</i>	<i>Yes depends on operating zone</i>
<i>Pain</i>	<i>Slight irritation</i>	<i>Sedation depended</i>
<i>Time</i>	<i>Less time</i>	<i>Time consuming</i>
<i>Suturing</i>	<i>No need</i>	<i>Yes in invasive procedures</i>
<i>Cost</i>	<i>Expensive</i>	<i>Less expensive</i>
<i>Postoperative complications</i>	<i>Minimal</i>	<i>More</i>



**1**

**Gingival  
Hiperplasion**

**Cases**

**2**

**Dental crown  
elevation**

**3**

**Generalized  
chronic gingivitis**

## Case 1: Gingival hyperplasion

- Patient (F) : S.M.
- 35 years old
- Extracted second premolar (25)
- Used soft tissue laser
- Option Gingivectomy
- Wave length: 810nm
- Power (cw): 5W
- Fiber type: 400 $\mu$ m



## Case 2: Crown lengthening

- Patient (F): N.P.
- 25 years old
- Gummy smile
- Used soft tissue laser
- Option Gingivectomy
- Wave length: 810nm
- Power (cw): 4W



## Case 3: Generalized chronic gingivitis

- Patient (M): I.C.
- 25 years old
- Generalized chronic gingival inflammation
- Intensive bleeding
- Used soft tissue laser
- Option : Biostimulation
- Wave length: 810nm
- Power: 0.3W
- Fiber type: 400 $\mu$ m
- 15 treatments
- 35 days
- 20 seconds exposure



## CONCLUSION

**Diode lasers are modern devices capable of precisely correcting gingival tissue defects, while eliminating the bleeding in meantime and reducing the lasting of the patient's treatment. They also offer an anti-inflammatory effect, improve the local circulation and stimulate the overall healing process of the tissue.**

A top-down view of a wooden desk with a typewriter, a notebook, a pinecone, glasses, and a box of color slides.

**Thank You**  
== For Your Attention ==