

All Ceramics Bridge for Perfect Smile (Case Report)

Darko Kocovski, Katerina Zlatanovska, Ljupka Lazarova, Verica Toneva, Sandra Atanasova



Teslić, Banja Vrućica, 11. i 12. 05. 2018. godine



Faculty of Medical Sciences, Dental Medicine, University "Goce Delcev" – Stip Republic of Macedonia

Background: The best make up on our face is smiling. All ceramics crown or bridges is the solutions for a beautiful smile that we all wish. All ceramics represent the highest achievements of modern dentistry. Aesthetic dentistry would be unthinkable without all ceramics. The purpose of this study was to show our management of smile design with all ceramics bridge.

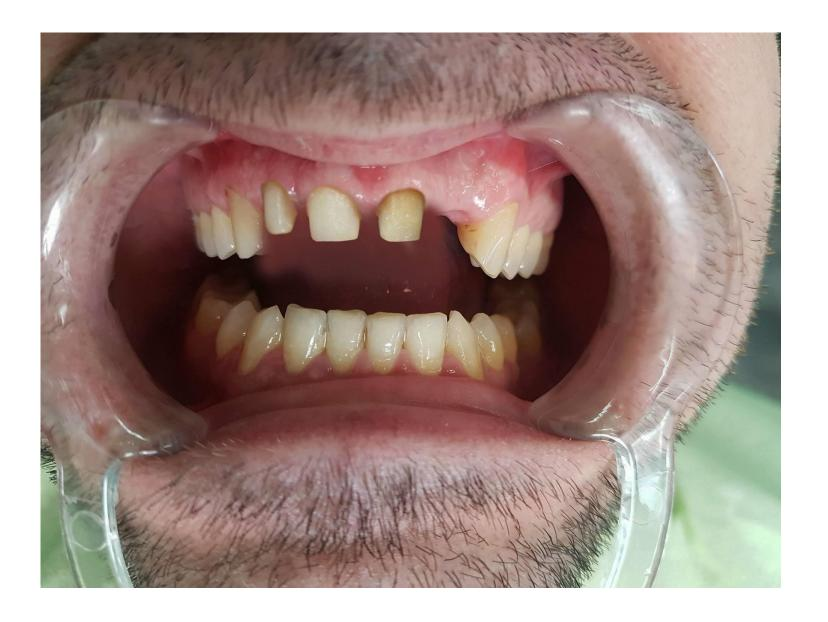

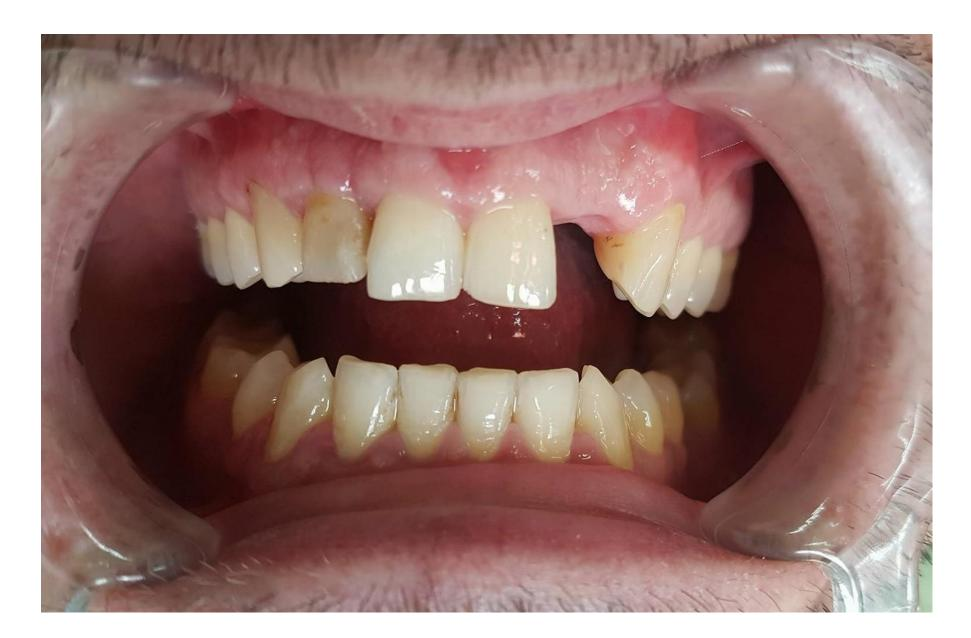

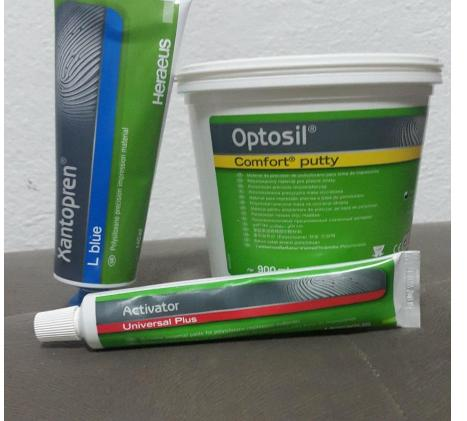

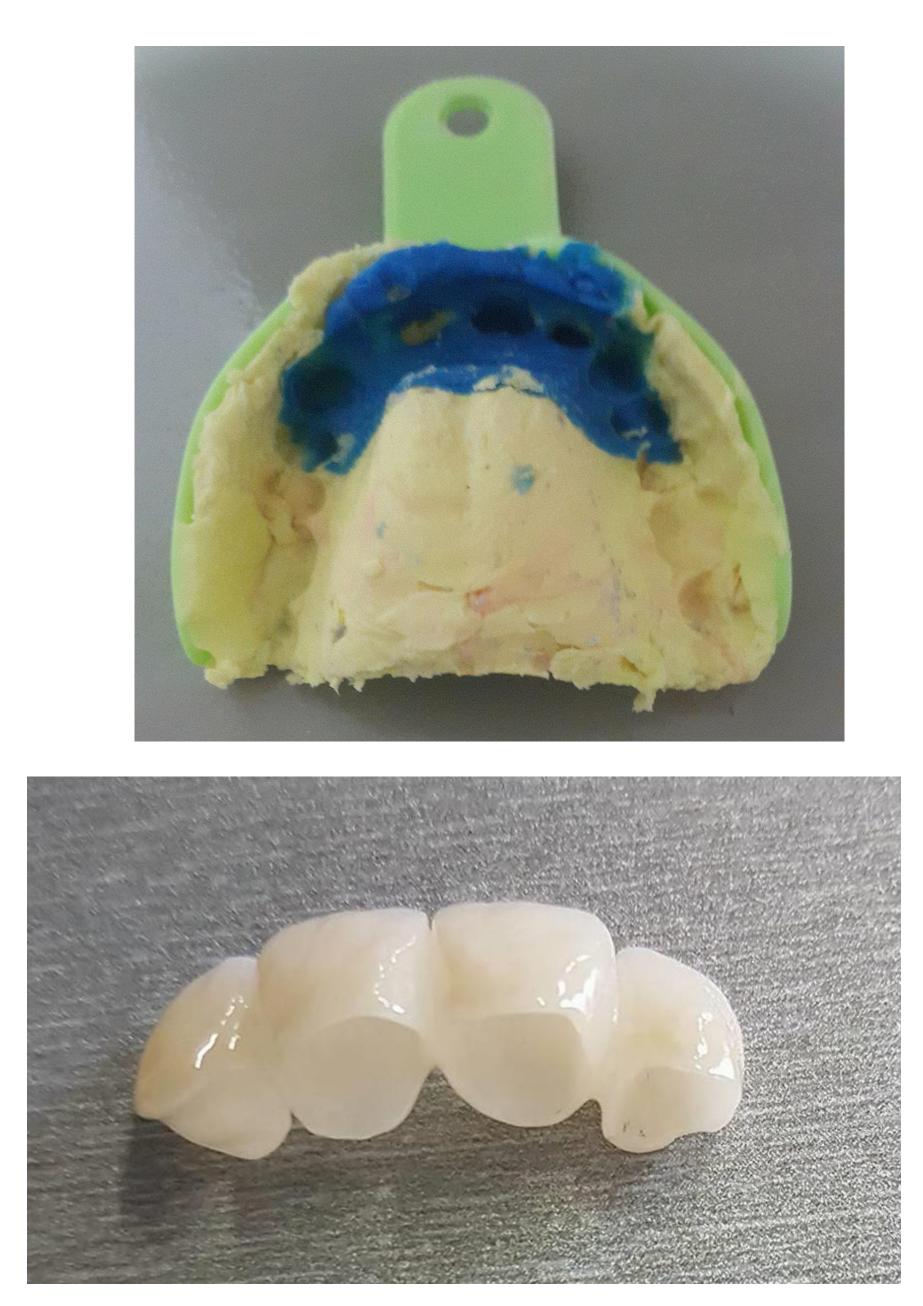

Case report: A 37 years old male patient visit our dental office searching for solution for his unsatisfactory smile appearance. Thought clinical examination, missing tooth, tooth discoloration after root canal treatment, low smile line and caries were found. All the solutions were offered to the patient, and a bridge was chosen all ceramics dental bridge as the best solution. A preparation on the three frontal teeth was made. Impressions were taken and sent to the laboratory where dental bridge with three anchor crown and one lateral pontic were made. After try-

in the bridge were cemented by light curing cement. After follow-

up there were no signs of changes in the bridge.

Conclusion: A patient was satisfied with the restoration done. All-ceramic systems achieving the esthetic results and cover all indications in fixed prosthodontics while.



